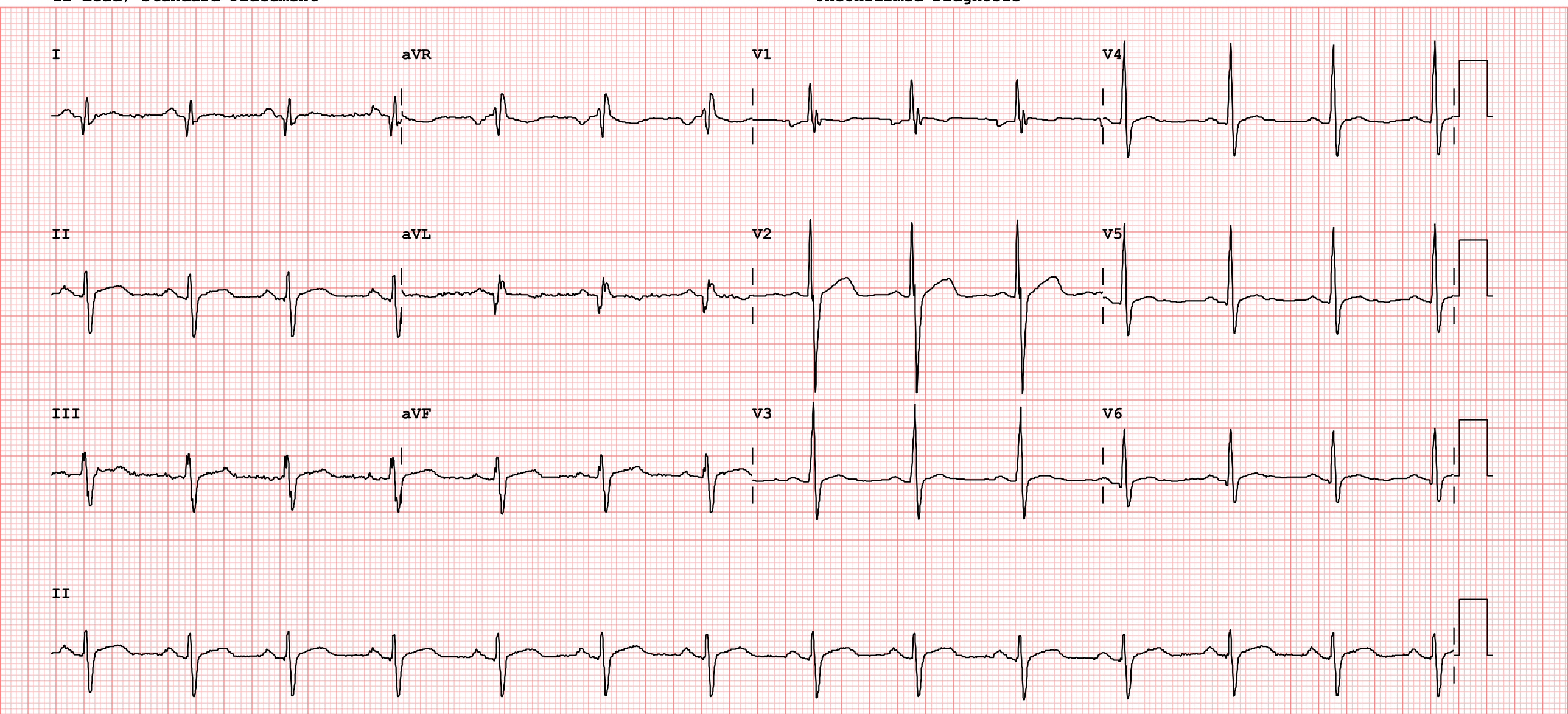
PULYALA ADITHYA 23/07/2022 10:11:41

26 Years Male SRINIVASA HEART CENTRE,HNK,WGL.

Rate	81	. SINUS RHYTHM	normal P axis, V-rate 50- 99
RR	741	. PROBABLE LEFT ATRIAL ENLARGEMENT	P >50mS, <-0.10mV V1
PR	162	. LAD, CONSIDER LEFT ANTERIOR FASCICULAR BLOCK	axis(240,-40), S>R II III aVF
QRSD	105	. RIGHT VENTRICULAR HYPERTROPHY	prominent R or R' w/ RAD or RAE
QT	381	. ABNORMAL LATERAL Q WAVES	Q >35mS, V5 V6 I aVL
QTcB	443	. ST ELEVATION, CONSIDER INFERIOR INJURY	ST >0.08mV, II III aVF
QTcF	421		
--AXIS--			
P	24		
QRS	252		
T	70		

- ABNORMAL ECG -

12 Lead; Standard Placement Unconfirmed Diagnosis



Device: Speed: 25 mm/sec Limb: 10 mm/mV Chest: 10.0 mm/mV F 60~ 0.15-150 Hz 100B CL P?